

Patient Name	Mrs. KHUSBU DAS	Client Name	Civil Hospital-P	Specimen Received	29/03/2019
Age/Sex	27 YRS/F	Client Code	MolQ1681P	Specimen Type	Tissue
Patient ID	011903290336	Ref. Doctor		Collection Date	29/03/2019
Specimen ID	MOLQ/B-540/19			Report Date	02/04/2019

SURGICAL PATHOLOGY REPORT

Gall Bladder

DIAGNOSIS

CHOLECYSTITIS

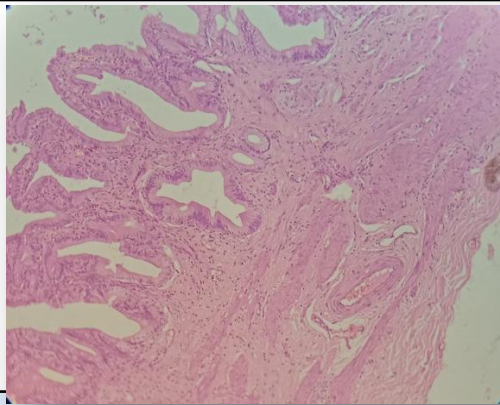

SPECIMEN

Gall Bladder

GROSS

Received 6.3x2.0 cm long gall bladder. Cut section shows no stones

Microscopy

- Section examined shows ulcerative mucosa and Rokitansky-Aschoff sinuses (irregularly shaped tubular structures lined by cuboidal lining epithelium with round to oval nucleus) with fibro collagenous tissue and inflammatory cells (lymphocytes).

Note : All biopsy specimen will be stored for 15 (fifteen) days, block and slides for 5 (five) years only from the time of receipt at the laboratory. No request, for any of the above, will be entertained after the due date.

Reference

- Rosai and Ackerman's Surgical Pathology.
- Modern Surgical Pathology.

Gulshan Yadav, MD
Consultant Pathologist