

<b>Patient Name</b>	Mrs. MEENA DEVI	<b>Client Name</b>	Accurate Path (C), Agra	<b>Specimen Received</b>	28-Mar-2019
<b>Age/Sex</b>	45 YRS/F	<b>Client Code</b>	MolQ1671CM	<b>Specimen Type</b>	Tissue
<b>Patient ID</b>	011903280046	<b>Ref. Doctor</b>	DR JYOTI GUPTA-MD	<b>Collection Date</b>	28-Mar-2019
<b>Specimen ID</b>	MOLQ/B-527/19			<b>Report Date</b>	01-Apr-2019

## SURGICAL PATHOLOGY REPORT

Uterus

### DIAGNOSIS

**CHRONIC CERVICITIS**

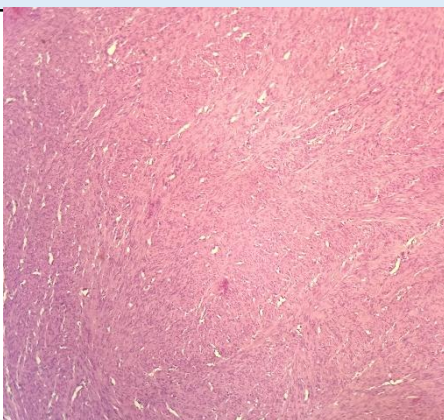

#### SPECIMEN

Uterus

#### GROSS

Received 9x4.2 cm uterus with cervix with unilarteral adnexa, ovary measuring 3x2 cm with tube.

#### Microscopy

Section examined shows

1. Endometrium with proliferative phase
2. Myometrium with superficial adenomyosis
3. Cervix with mononuclear inflammatory cells
4. Ovary with luteal cyst and tube unremarkable

**Note :** All biopsy specimen will be stored for 15 (fifteen)days, block and slides for 5(five) years only from the time of receipt at the laboratory. No request ,for any of the above ,will be entertained after the due date.

A handwritten signature in black ink, appearing to read 'Gulshan', written over a light blue rectangular background.

**Gulshan Yadav, MD  
Consultant Pathologist**

#### Reference

- i) Rosai and Ackerman's Surgical Pathology.
- ii) Modern Surgical Pathology.