

Patient Name	Miss. RAJNISH	Client Name	Ashtha Path Lab-B	Specimen Received	26/03/2019
Age/Sex	25 YRS/F	Client Code		Specimen Type	Tissue
Patient ID	011903260342	Ref. Doctor		Collection Date	26/03/2019
Specimen ID	MOLQ/B-509/19			Report Date	29/03/2019

SURGICAL PATHOLOGY REPORT

Pereputial skin

DIAGNOSIS

Non Specific inflammation.

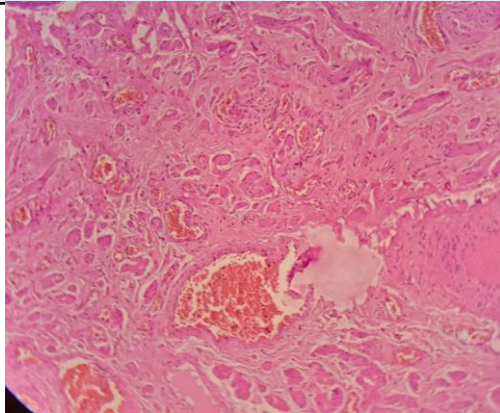

SPECIMEN

Pereputial skin

GROSS

Received 3.6x1.1cm long greyish white tissue piece .

Microscopy

1. Section examined shows Squamous lining epithelial with small round nucleus. Deeper tissue shows fibro collagenous tissue with large number of inflammatory cells. No granuloma and no malignant cells seen.

Note : All biopsy specimen will be stored for 15 (fifteen)days, block and slides for 5(five) years only from the time of receipt at the laboratory. No request ,for any of the above ,will be entertained after the due date.

Reference

- i) Rosai and Ackerman's Surgical Pathology.
- ii) Modern Surgical Pathology.

**Gulshan Yadav, MD
Consultant Pathologist**