

Patient Name	Mr. AYAN	Client Name	Global Diagnostic Center, Tauru	Specimen Received	25-Mar-2019
Age/Sex	08/M	Client Code	MolQ1703P	Specimen Type	Tissue
Patient ID	011903250289	Ref. Doctor		Collection Date	25-Mar-2019
Specimen ID	MOLQ/B-503-19			Report Date	29-Mar-2019

SURGICAL PATHOLOGY REPORT
Appendicular Lump with Abscess

DIAGNOSIS

INFLAMMATORY LESION (ABSCESS)

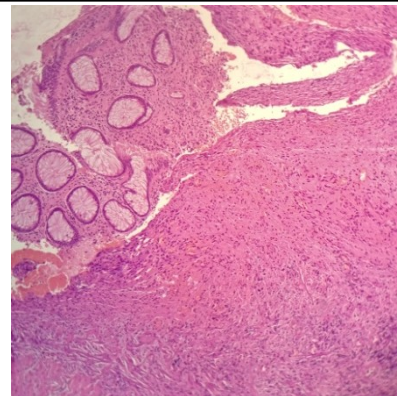

SPECIMEN

Appendicular Lump with Abscess

GROSS

Received two greyish white tissue pieces measuring 2.1x0.2 cms, 1.2 x0.3 cms.

Microscopy

1. Section examined shows submucosal glands, muscle bundles with fibro collageneous tissue and inflammatory cells (Polymorphs, Lymphocytes with Histiocytes)
2. No malignant cells and no granuloma seen.

Note : All biopsy specimen will be stored for 15 (fifteen)days, block and slides for 5(five) years only from the time of receipt at the laboratory. No request ,for any of the above ,will be entertained after the due date.

Reference

- i) Rosai and Ackerman's Surgical Pathology.
- ii) Modern Surgical Pathology.

Gulshan Yadav, MD
Consultant Pathologist