

Patient Name	Mrs. ANITA	Client Name	Lalita Memorial Hospital Pvt. Ltd	Specimen Received	23/03/2019
Age/Sex	35 YRS/F		(Rewari)	Specimen Type	Tissue
Patient ID	011903230361	Client Code	MolQ1652P	Collection Date	23/03/2019
Specimen ID	MOLQ/B-491/19	Ref. Doctor		Report Date	28/03/2019

SURGICAL PATHOLOGY REPORT

Cervical Biopsy

DIAGNOSIS

NON-SPECIFIC INFLAMMATION

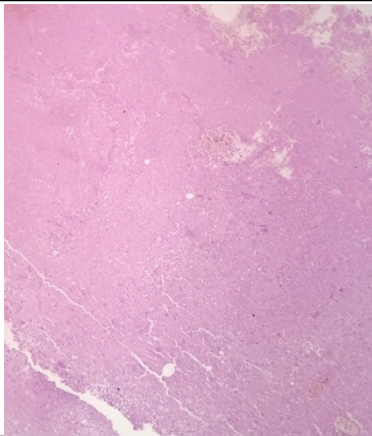

SPECIMEN

Cervical Biopsy

GROSS

Received 1x1cm greyish white tissue piece.

Microscopy

1. Section examined shows endocervical glands with columnar lining epithelium with round to oval nucleus with stromal cells and inflammatory cells.
2. No malignant cells and no granuloma seen.

Note : All biopsy specimen will be stored for 15 (fifteen)days, block and slides for 5(five) years only from the time of receipt at the laboratory. No request ,for any of the above ,will be entertained after the due date.

Reference

- i) Rosai and Ackerman's Surgical Pathology.
- ii) Modern Surgical Pathology.

Gulshan Yadav, MD
Consultant Pathologist