

Patient Name	Ms. GULSHANA	Client Name	Bandipora Collection Centre,	Specimen Received	22/03/2019
Age/Sex	45 YRS/F		Jammu & Kashmir	Specimen Type	Tissue
Patient ID	011903230003	Client Code	MolQ1929P	Collection Date	22/03/2019
Specimen ID	MOLQ/B-483/19	Ref. Doctor	DR ISHFAQ	Report Date	28/03/2019

SURGICAL PATHOLOGY REPORT

Swelling Scalp (Cyst)

DIAGNOSIS

BENIGN LESION

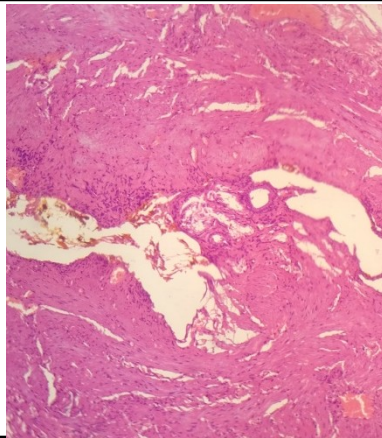

SPECIMEN

Swelling Scalp (Cyst)

GROSS

Received 3x2 cm greyish white tissue piece.

Microscopy

1. Section examined shows squamous lining epithelium with small round nucleus with fibrocollagenous tissue and keratin flakes.
2. No malignant cells and no granuloma seen.

Note : All biopsy specimen will be stored for 15 (fifteen)days, block and slides for 5(five) years only from the time of receipt at the laboratory. No request ,for any of the above ,will be entertained after the due date.

Reference

- i) Rosai and Ackerman's Surgical Pathology.
- ii) Modern Surgical Pathology.

Gulshan Yadav, MD
Consultant Pathologist