

Patient Name	Mr. MANEESH KUMAR	Client Name	Sunrise Diagnostic Centre,	Specimen Received	24-Mar-2019
Age/Sex	16/M		Agra	Specimen Type	Tissue
Patient ID	011903240007	Client Code	MolQ1358CM	Collection Date	24-Mar-2019
Specimen ID	MOLQ/B-489-19	Ref. Doctor	DR.KAMLESH TANDAN	Report Date	26-Mar-2019

SURGICAL PATHOLOGY REPORT

Multiple cervical lymph nodes (Right Jugular Chain)

DIAGNOSIS

NON-HODGKINS LYMPHOMA

Advised: Immunohistochemistry studies with CD5, CD23 and CD 43 markers for further evaluation and categorization of Non-Hodgkins Lymphoma.

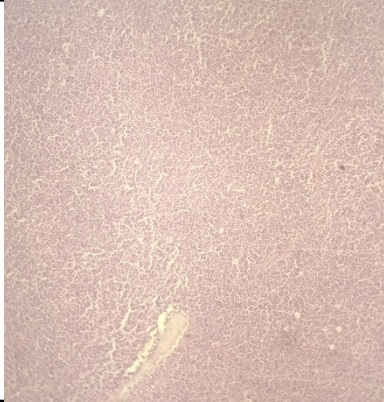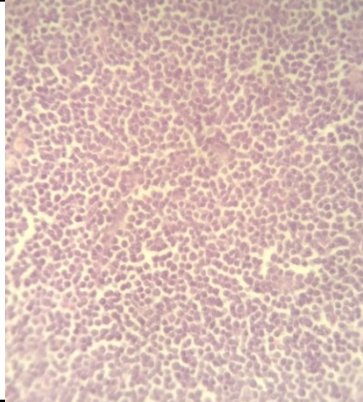

SPECIMEN

Multiple cervical lymph nodes (Right Jugular Chain)

Microscopy

- Section examined shows effacement of lymphoid architecture with monotonous population of small round monomorphic lymphocytes with clumped chromatin, inconspicuous nucleoli and scanty mitotic activities.
- Presence of few occasional centrocytes.
- No granuloma seen.

Note : All biopsy specimen will be stored for 15 (fifteen) days, block and slides for 5 (five) years only from the time of receipt at the laboratory. No request, for any of the above, will be entertained after the due date.

GROSS

Received three slides labeled as K-640 A1, K-640 A2, K-640 B.

Reference

- Rosai and Ackerman's Surgical Pathology.
- Modern Surgical Pathology.

Gulshan Yadav, MD
Consultant Pathologist