

Patient Name	Mrs. SABA BEGAM	Client Name	Patients Care Clinical Laboratory	Specimen Received	18-Mar-2019
Age/Sex	35/F		Jammu & Kashmir	Specimen Type	Tissue
Patient ID	011903170279	Client Code	MolQ1839P	Collection Date	18-Mar-2019
Specimen ID	MOLQ/B-454-19	Ref. Doctor	GEO PHARMACY / OPD	Report Date	25-Mar-2019

SURGICAL PATHOLOGY REPORT

Polyp

DIAGNOSIS

POLYP WITH NON SPECIFIC INFLAMMATION

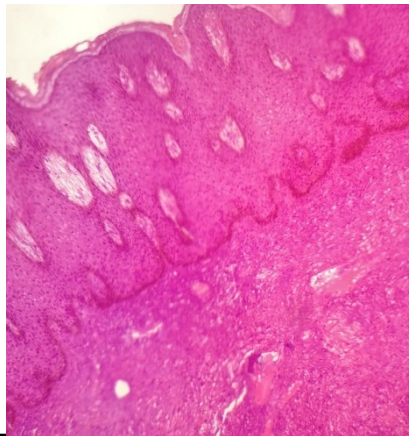

SPECIMEN

Polyp

GROSS

Received 3x4 cm greyish white tissue piece.

Microscopy

- Section examined shows squamous lining epithelium with small round nucleus. Deeper tissue shows fibrocollagenous tissue, blood vessels with few inflammatory cells. No granuloma and no malignant cells seen.

Note : All biopsy specimen will be stored for 15 (fifteen)days, block and slides for 5(five) years only from the time of receipt at the laboratory. No request ,for any of the above ,will be entertained after the due date.

Reference

- Rosai and Ackerman's Surgical Pathology.
- Modern Surgical Pathology.

Gulshan Yadav, MD
Consultant Pathologist