

<b>Patient Name</b>	<b>Mr. MOHIT (26987)</b>	<b>Client Name</b>	Pushpanjali Hospital (Rewari)	<b>Specimen Received</b>	15-Mar-2019
<b>Age/Sex</b>	25/M	<b>Client Code</b>	MolQ1789CM	<b>Specimen Type</b>	Tissue
<b>Patient ID</b>	011903150339	<b>Ref. Doctor</b>	DR.KAMAL	<b>Collection Date</b>	15-Mar-2019
<b>Specimen ID</b>	MOLQ/B-437-19			<b>Report Date</b>	25-Mar-2019

## SURGICAL PATHOLOGY REPORT

Tunica Vaginitis?

### DIAGNOSIS

**NON-SPECIFIC INFLAMMATION**

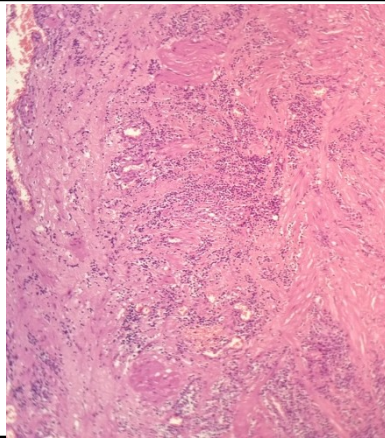

#### SPECIMEN

Tunica Vaginitis?

#### GROSS

Received two tissue piece 3x2cm, 2.5x2 cm greyish white tissue piece.

#### Microscopy

1. Section examined shows fibrocollagenous tissue with mononuclear inflammatory cells (lymphocytes, centrocytes, plasma cells and histiocytes) with muscle bundles.
2. No granuloma and no malignant cells seen.

**Note :** All biopsy specimen will be stored for 15 (fifteen)days, block and slides for 5(five) years only from the time of receipt at the laboratory. No request ,for any of the above ,will be entertained after the due date.

#### Reference

- i) Rosai and Ackerman's Surgical Pathology.
- ii) Modern Surgical Pathology.

A handwritten signature in black ink, appearing to read 'Gulshan', written over a light blue rectangular background.

**Gulshan Yadav, MD**  
Consultant Pathologist