

Patient Name	Mrs. PREM WATI DEVI	Client Name	Accurate Path (C), Agra	Specimen Received	20-Mar-2019
Age/Sex	42/F	Client Code	MolQ1671CM	Specimen Type	Tissue
Patient ID	011903200070	Ref. Doctor	DR. JYOTI GUPTA	Collection Date	20-Mar-2019
Specimen ID	MOLQ/B-466/19			Report Date	24-Mar-2019

SURGICAL PATHOLOGY REPORT

Uterus

DIAGNOSIS

LEIOMYOMA

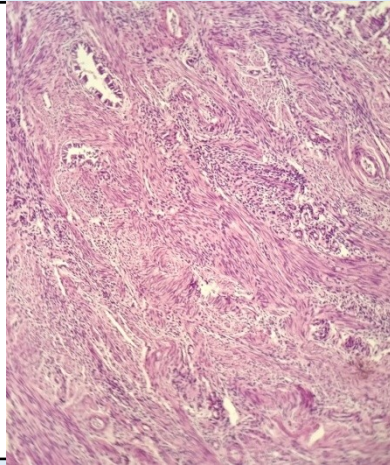

SPECIMEN

Uterus

GROSS

Received 7x5 cm autolysed greyish white tissue mass.

Microscopy

1. Section examined shows interlacing muscle bundles.
2. No granuloma and no malignant cells seen.

Note : All biopsy specimen will be stored for 15 (fifteen) days, block and slides for 5 (five) years only from the time of receipt at the laboratory. No request, for any of the above, will be entertained after the due date.

Reference

- i) Rosai and Ackerman's Surgical Pathology.
- ii) Modern Surgical Pathology.

A handwritten signature in black ink, appearing to read 'Gulshan', written over a light blue rectangular background.

Gulshan Yadav, MD
Consultant Pathologist