

Patient Name	Mrs. MAMTA	Client Name	Civil Hospital-P, Gurgaon	Specimen Received	19-Mar-2019
Age/Sex	23/F	Client Code	MolQ1681P	Specimen Type	Tissue
Patient ID	011903190261	Ref. Doctor		Collection Date	19-Mar-2019
Specimen ID	MOLQ/B-469-19			Report Date	24-Mar-2019

SURGICAL PATHOLOGY REPORT

Dermoid Cyst ? Sebaceous Cyst?

DIAGNOSIS

DERMOID CYST

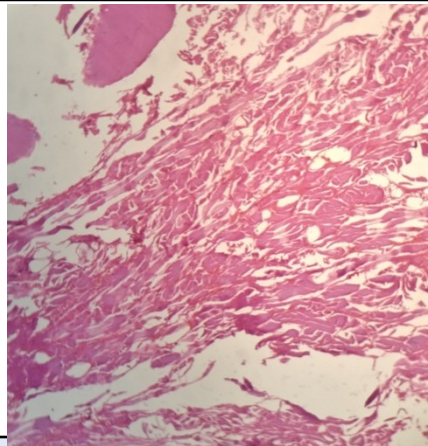

SPECIMEN

Dermoid Cyst ? Sebaceous Cyst?

GROSS

Received 4x2.8 cm greyish white tissue piece.
Cut section shows cheesy material.

Microscopy

1. Section examined shows squamous lining epithelium, keratin, muscle bundles, mature adipose cells.
2. No malignant cells and no granuloma seen.

Note : All biopsy specimen will be stored for 15 (fifteen)days, block and slides for 5(five) years only from the time of receipt at the laboratory. No request ,for any of the above ,will be entertained after the due date.

Reference

- i) Rosai and Ackerman's Surgical Pathology.
- ii) Modern Surgical Pathology.

Gulshan Yadav, MD
Consultant Pathologist