

Patient Name	Ms. SANGEETA SAXENA	Client Name	Accurate Path (C), Agra	Specimen Received	17-Mar-2019
Age/Sex	45/F	Client Code	MolQ1671CM	Specimen Type	Tissue
Patient ID	011903170005	Ref. Doctor		Collection Date	17-Mar-2019
Specimen ID	MOLQ/B-447-19			Report Date	22-Mar-2019

SURGICAL PATHOLOGY REPORT

Lip Swelling

DIAGNOSIS

ORAL FIBROMA

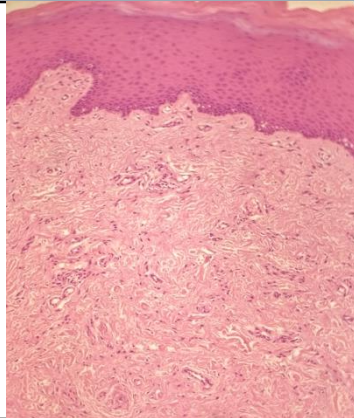

SPECIMEN

Lip Swelling

GROSS

Received 1x1 cm greyish white tissue piece, firm in consistency.

Microscopy

- Section examined shows parakeratinized stratified squamous epithelium with atrophic to hyperplastic areas with long and slender (few fused) rete pegs overlying the connective tissue stroma.
- Connective tissue stroma reveals thick bundles of collagen fibers with fibrocytes and mild and focal inflammatory cells.

Note : All biopsy specimen will be stored for 15 (fifteen)days, block and slides for 5(five) years only from the time of receipt at the laboratory. No request ,for any of the above ,will be entertained after the due date.

Reference

- Rosai and Ackerman's Surgical Pathology.
- Modern Surgical Pathology.
- Shafer's, 7th Edition

Tina Bhardwaj, MDS
Consultant Oral Histopathologist

Gulshan Yadav, MD
Consultant Pathologist