

Patient Name	Mr. SAKIB AH	Client Name	Patients Care Clinical	Specimen Received	18/03/2019
Age/Sex	18 Years/Male		Laboratory, Jammu & Kashmir	Specimen Type	Tissue
Patient ID	011903170280	Client Code	MolQ1839P	Collection Date	18/01/2018
Specimen ID	MOLQ/B-453/19	Ref. Doctor		Report Date	19/01/2018

SURGICAL PATHOLOGY REPORT

APPENDIX.

DIAGNOSIS

ACUTE APPENDICITIS

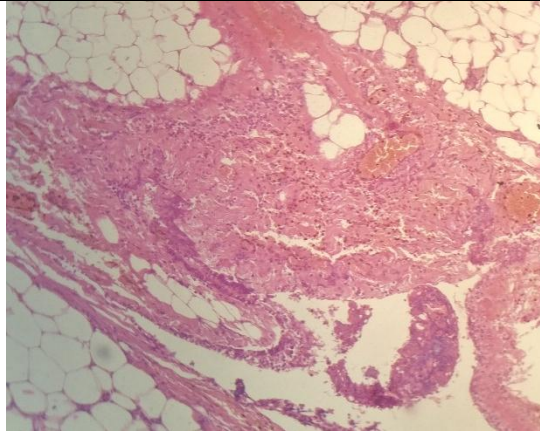

SPECIMEN

Appendix.

GROSS

Received 4.1x1.2cm long appendix with mesoappendix..

Microscopy

1. Section examined shows lymphoid follicles with ulcerative mucosa. Deeper tissue shows inflammatory cells (polymorphs, lymphocytes and few histiocytes).

Note : All biopsy specimen will be stored for 15 (fifteen)days, block and slides for 5(five) years only from the time of receipt at the laboratory. No request ,for any of the above ,will be entertained after the due date.

Reference

- i) Rosai and Ackerman's Surgical Pathology.
- ii) Modern Surgical Pathology.

Gulshan Yadav, MD
Consultant Pathologist