

Patient Name	Mr. SALEEM	Client Name	Advance Lab, Badshahpur	Specimen Received	17/03/2019
Age/Sex	24 Years/Male	Client Code	MolQ1878P	Specimen Type	Tissue
Patient ID	011903170031	Ref. Doctor		Collection Date	17/03/2019
Specimen ID	MOLQ/B-449/19			Report Date	19/03/2019

SURGICAL PATHOLOGY REPORT

Right breast

DIAGNOSIS

Gynecomastia (Right Breast)

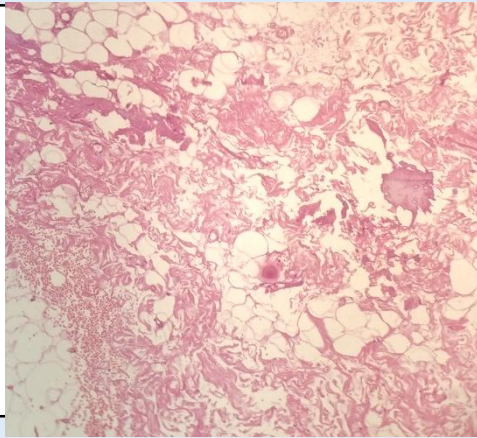

SPECIMEN

Right breast

GROSS

Received 6.5x6cm greyish white tissue piece with surrounding fatty tissue.

Microscopy

1. Section examined shows ducts, fibrocollagenous tissue and mature adipose cell.
2. No granuloma and malignant cells seen.

Note : All biopsy specimen will be stored for 15 (fifteen)days, block and slides for 5(five) years only from the time of receipt at the laboratory. No request ,for any of the above ,will be entertained after the due date.

Reference

- i) Rosai and Ackerman's Surgical Pathology.
- ii) Modern Surgical Pathology.

Gulshan Yadav, MD
Consultant Pathologist