

Patient Name	CHHAVI	Client Name	Path Star Diagnostic	Specimen Received	14/03/2019
Age/Sex	30 YRS/F	Client Code		Specimen Type	Tissue
Patient ID	011903140203	Ref. Doctor		Collection Date	14/03/2019
Specimen ID	MOLQ/B-425/19			Report Date	18/03/2019

SURGICAL PATHOLOGY REPORT

Wart

DIAGNOSIS

WART (VIRAL ETIOLOGY)

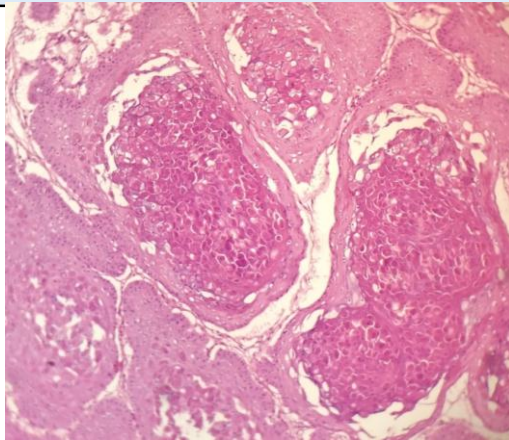

SPECIMEN

Wart

GROSS

Received multiple greyish white tissue piece with hair.

Microscopy

1. Section examined shows squamous lining epithelium with mild hyperplasia and parakeratosis and hyperkeratosis with round to oval nucleus with mild anisonucleosis with viral inclusion bodies.

Note : All biopsy specimen will be stored for 15 (fifteen) days, block and slides for 5 (five) years only from the time of receipt at the laboratory. No request, for any of the above, will be entertained after the due date.

Reference

- i) Rosai and Ackerman's Surgical Pathology.
- ii) Modern Surgical Pathology. *Report generated at MolQ Laboratory, Gurgaon*

Gulshan Yadav, MD
Consultant Pathologist