

Patient Name	MANISH	Client Name	Civil Hospital-P	Specimen Received	14/03/2019
Age/Sex	17 YRS/F	Client Code	MolQ1681P	Specimen Type	Tissue
Patient ID	011903140114	Ref. Doctor		Collection Date	14/03/2019
Specimen ID	MOLQ/B-426/19			Report Date	18/03/2019

SURGICAL PATHOLOGY REPORT

Appendix

DIAGNOSIS

ACUTE APPENDICITIS.

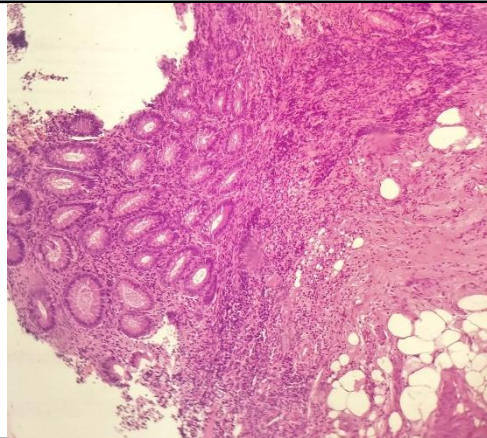

SPECIMEN

Appendix

GROSS

Received 6x2.8 cm greyish white tissue piece.

Microscopy

1. Section examined shows lymphoid follicles with ulcerative mucosa. Deeper tissue shows inflammatory cells (polymorphs and lymphocytes).

Note : All biopsy specimen will be stored for 15 (fifteen)days, block and slides for 5(five) years only from the time of receipt at the laboratory. No request ,for any of the above ,will be entertained after the due date.

Reference

- i) Rosai and Ackerman's Surgical Pathology.
- ii) Modern Surgical Pathology. *Report generated at MolQ Laboratory, Gurgaon*

Gulshan Yadav, MD
Consultant Pathologist