

Patient Name	SARLA-26835	Client Name	Pushpanjali Hospital (Rewari)	Specimen Received	13/03/2019
Age/Sex	45 Years/Female	Client Code	MolQ1789CM	Specimen Type	Tissue
Patient ID	011903130463	Ref. Doctor	DR KIRAN	Collection Date	13/03/2019
Specimen ID	MOLQ/B-422/19			Report Date	18/03/2019

SURGICAL PATHOLOGY REPORT

Uterus

DIAGNOSIS

LEIOMYOMA

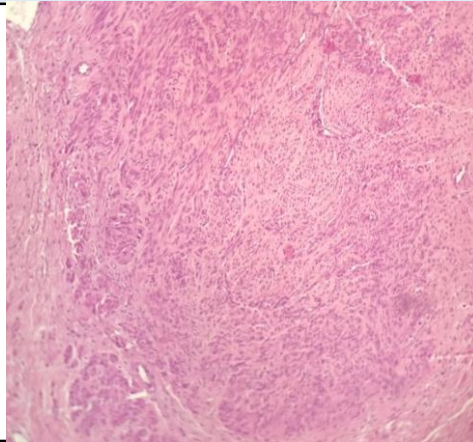

SPECIMEN

Uterus

GROSS

Received 14x8 cm uterus with cervix with 2x8 cm fibroid with obliterating endometrium with

Microscopy

Section examined shows

1. Fibroid with interlacing muscle bundles
2. Cervix with mononuclear inflammatory cells
3. Bilateral tubes confirmed and unremarkable.

Note : All biopsy specimen will be stored for 15 (fifteen) days, block and slides for 5 (five) years only from the time of receipt at the laboratory. No request, for any of the above, will be entertained after the due date.

Reference

- i) Rosai and Ackerman's Surgical Pathology.
- ii) Modern Surgical Pathology. *Report generated at MolQ Laboratory, Gurgaon*

A handwritten signature in black ink, appearing to read 'Gulshan'.

Gulshan Yadav, MD
Consultant Pathologist