Patient Name Age/Sex	Mrs. AASMINA 35/F	Client Name	Indian Diagnostics, Wazirabad	Specimen Received Specimen Type	12-Feb-2019 Tissue
Patient ID	011903120542	Client Code	MOLQ1141CM	Collection Date	12-Feb-2019
Specimen ID	MOLQ/B-410/19	Ref. Doctor		Report Date	16-Feb-2019

SURGICAL PATHOLOGY REPORT

Endometriosis? Blood Clot?

Retained Product Of Conception.

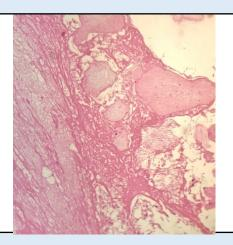

SPECIMEN

Product of conception

GROSS

Received multiple greyish white tissue piece.

Microscopy

1. Section examined shows trophoblastic cells and broken glands and fibrin, blood clot.

Note: All biopsy specimen will be stored for 15 (fifteen) days, block and slides for 5 (five) years only from the time of receipt at the laboratory. No request for any of the above, will be entertained after the due date.

Reference

- i) Rosai and Ackerman's Surgical Pathology.
- ii) Modern Surgical Pathology.

Gulshan Yadav, MD Consultant Pathologist

Report generated at MolQ Laboratory, Gurgaon