

Patient Name	Mrs. KOUSAR AKHTER	Client Name	Forever Labs,	Specimen Received	11-Mar-2019
Age/Sex	38/F		Jammu & Kashmir	Specimen Type	Wax Block
Patient ID	011903110358	Client Code		Collection Date	11-Mar-2019
Specimen ID	MOLQ/B-407/19	Ref. Doc		Report Date	15-Mar-2019

SURGICAL PATHOLOGY REPORT

Breast Swelling

DIAGNOSIS

PAS NEGATIVE FOR FUNGAL STAIN

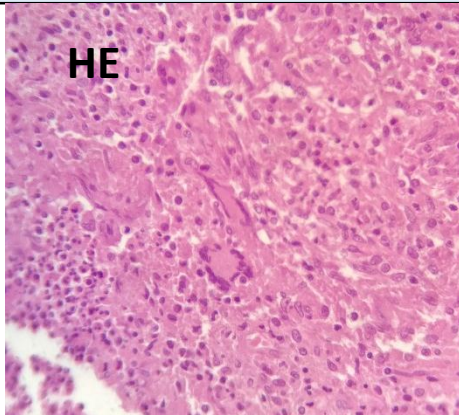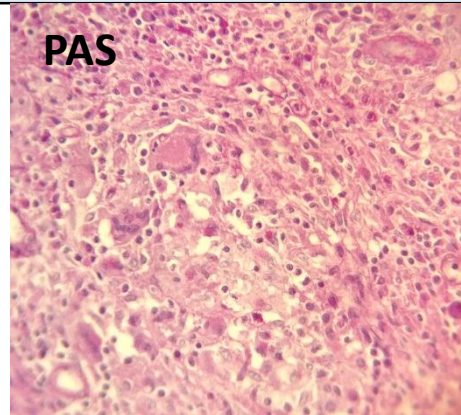

SPECIMEN

Breast Swelling

GROSS

Received two wax block labeled as B-43148/18 for PAS Staining

Microscopy

1. Section examined shows no fungal hyphae and no spores seen.

Note : All biopsy specimen will be stored for 15 (fifteen) days, block and slides for 5 (five) years only from the time of receipt at the laboratory. No request ,for any of the above will be entertained after the due date.

Reference

- i) Rosai and Ackerman's Surgical Pathology.
- ii) Modern Surgical Pathology.

Gulshan Yadav, MD
Consultant Pathologist