

Patient Name	Mr. CHAVNATH -26562	Client Name	Pushpanjali Hospital	Specimen Received	08/03/2019
Age/Sex	36 YRS/M		(Rewari)	Specimen Type	Tissue
Patient ID	011903080437	Client Code	MolQ1789CM	Collection Date	08/03/2019
Specimen ID	MOLQ/B-381/19 (2)			Report Date	13/03/2019

SURGICAL PATHOLOGY REPORT

Worm ova? Fat globule?

DIAGNOSIS

Kindly correlate clinically.

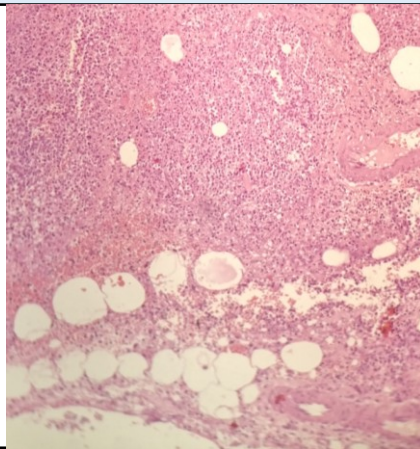

SPECIMEN

Worm ova? Fat globule?

GROSS

Received 2x1.5 and 0.5x0.5cm yellowish tissue piece.

Microscopy

- Section examined shows mature adipose cells with fibro collagenous tissue. NO granuloma and no malignant cells seen.

Note : All biopsy specimen will be stored for 15 (fifteen) days, block and slides for 5 (five) years only from the time of receipt at the laboratory. No request, for any of the above, will be entertained after the due date.

Reference

- Rosai and Ackerman's Surgical Pathology.
- Modern Surgical Pathology.

Gulshan Yadav, MD
Consultant Pathologist