

<b>Patient Name</b>	<b>Mrs. BIRMATI W/O VINOD</b>	<b>Client Name</b>	Lalita Memorial Hospital	<b>Specimen Received</b>	07/03/2019
<b>Age/Sex</b>	26 YRS/F		Pvt. Ltd. (Rewari)	<b>Specimen Type</b>	Tissue
<b>Patient ID</b>	011903070258	<b>Client Code</b>	MolQ1652P	<b>Collection Date</b>	07/03/2019
<b>Specimen ID</b>	MOLQ/B-377/19			<b>Report Date</b>	11/03/2019

**SURGICAL PATHOLOGY REPORT**

Product of conception

**DIAGNOSIS**

**Kindly co-relate with clinical findings.**

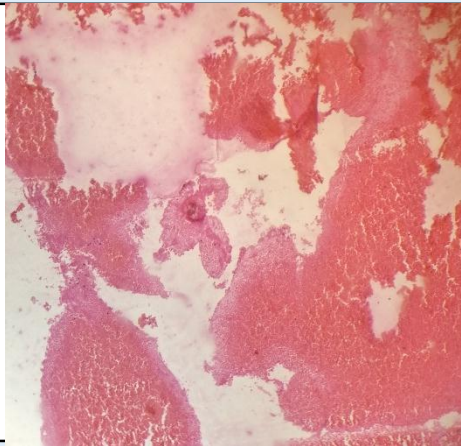

**SPECIMEN**

Product of conception

**GROSS**

Received multiple greyish white tissue piece with blood clot.

**Microscopy**

1. Section examined shows only blood clot.
2. No trophoblastic cells and no villi seen.

**Note :** All biopsy specimen will be stored for 15 (fifteen)days, block and slides for 5(five) years only from the time of receipt at the laboratory. No request ,for any of the above ,will be entertained after the due date.

**Reference**

- i) Rosai and Ackerman's Surgical Pathology.
- ii) Modern Surgical Pathology. *Report generated at MolQ Laboratory, Gurgaon*

**Gulshan Yadav, MD**  
**Consultant Pathologist**