

Patient Name	Mrs. DULI MADHUA	Client Name	Civil Hospital-P	Specimen Received	07/03/2019
Age/Sex	53 Years/Female		Gurgaon	Specimen Type	Tissue
Patient ID	011903070108	Client Code	MolQ1681P	Collection Date	07/03/2019
Specimen ID	MOLQ/B-371/19			Report Date	11/03/2019

SURGICAL PATHOLOGY REPORT

Uterus

DIAGNOSIS

Chronic Cervicitis With Simple Hyperplasia Without Atypia .

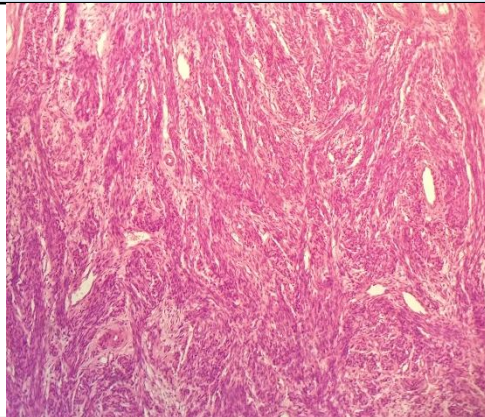

SPECIMEN

Uterus

GROSS

Received 9x4.5cm long uterus with cervix.

Microscopy

Section examined shows

1. Endometrium with simple hyperplasia without atypia.
2. Myometrium with superficial adenomyosis.
3. Cervix with mononuclear inflammatory cells.

Note : All biopsy specimen will be stored for 15 (fifteen) days, block and slides for 5 (five) years only from the time of receipt at the laboratory. No request ,for any of the above will be entertained after the due date.

Reference

- i) Rosai and Ackerman's Surgical Pathology.
- ii) Modern Surgical Pathology.

**Gulshan Yadav, MD
Consultant Pathologist**