Patient Name	RANJU YADAV	Client Name	Kamal Hospital and	Specimen Received	06/03/2019
Age/Sex	32 YRS/F		Maternity Centre	Specimen Type	Tissue
Patient ID	011903050076			Collection Date	06/03/2019
Specimen ID	MOLQ/B-360/19			Report Date	12/03/2019

SURGICAL PATHOLOGY REPORT

Scar LSCS site? Subcutaneous nodule

DIAGNOSIS

Deciduosis in a Cesarian scar.

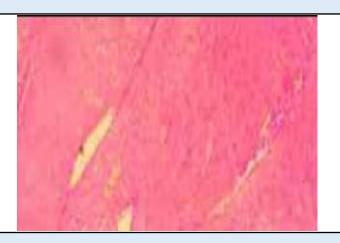

SPECIMEN GROSS

Scar LSCS site ? Subcutaneous Received 7x2cm greyish white tissue piece with skin.

Microscopy

Sections show sheets and lobules of decidual tissue with large round to polygonal cells having eosinophilic cytoplasm which is vacuolated at places. Nuclei are bland with uniform chromatin . No atypia is noticed in these cells. Thich fibrous bands are seen . A few compressed out glands with cuboidal lining are present . Pseudoinfiltration into surrounding adipose tissue is seen.

Note: All biopsy specimen will be stored for 15 (fifteen)days, block and slides for 5(five) years only from the time of receipt at the laboratory. No request ,for any of the above ,will be entertained after the due date.

Reference

- i) Rosai and Ackerman's Surgical Pathology.
- ii) Modern Surgical Pathology. Report generated at MolQ Laboratory, Gurgaon

Gulshan Yadav, MD Consultant Pathologist