

Patient Name	Mr. GHANI RAM-25729	Client Name	Pushpanjali Hospital (Rewari)	Specimen Received	04-Mar-2019
Age/Sex	69/M	Client Code	MolQ1789CM	Specimen Type	Tissue
Patient ID	011903040308	Ref. Doctor	DR.KULDEEP	Collection Date	04-Mar-2019
Specimen ID	MOLQ/B-346-19			Report Date	08-Mar-2019

SURGICAL PATHOLOGY REPORT

HEMORRHOIDS

DIAGNOSIS

HEMORRHOIDS

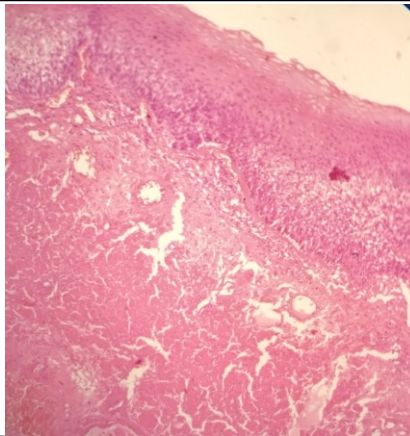

SPECIMEN

Hemorrhoids

GROSS

Received multiple greyish white tissue piece measuring 2x2cm and 2x3cm.

Microscopy

1. Section examined shows submucosal glands, fibro collagenous tissue with blood vessels.
2. No granuloma and no malignant cells seen.

Note : All biopsy specimen will be stored for 15 (fifteen)days, block and slides for 5(five) years only from the time of receipt at the laboratory. No request ,for any of the above ,will be entertained after the due date.

Reference

- i) Rosai and Ackerman's Surgical Pathology.
- ii) Modern Surgical Pathology.

Gulshan Yadav, MD
Consultant Pathologist