

Patient Name	Mrs. MUNESH	Client Name	La lita Memorial Hospital	Specimen Received	03/03/2019
Age/Sex	39 Years/Female		Pvt. Ltd. (Rewari)	Specimen Type	Tissue
Patient ID	011903030181	Client Code	MolQ1652P	Collection Date	03/03/2019
Specimen ID	MOLQ/B-336/19	Ref. Doctor		Report Date	07/03/2019

SURGICAL PATHOLOGY REPORT

Uterus

DIAGNOSIS

LEIOMYOMA

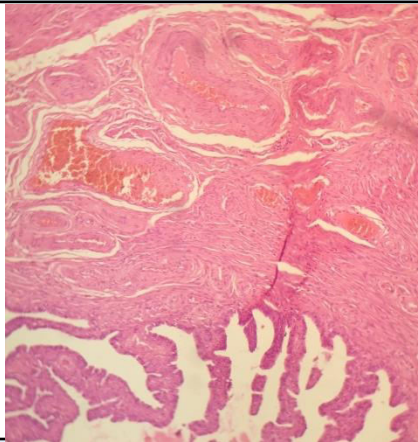

SPECIMEN

Uterus

GROSS

Received 10x4 cm uterus with cervix with unilateral adnexa, ovary shows 3x2 cm cyst.

Microscopy

Section examined shows

1. Endometrium with proliferative phase
2. Myometrium with muscle bundles
3. Cervix with mononuclear inflammatory cells
4. Fibroid with interlacing muscle bundles
5. Ovary and tube unremarkable

Note : All biopsy specimen will be stored for 15 (fifteen) days, block and slides for 5 (five) years only from the time of receipt at the laboratory. No request, for any of the above, will be entertained after the due date.

Reference

- i) Rosai and Ackerman's Surgical Pathology.
- ii) Modern Surgical Pathology. Report generated at MolQ Laboratory, Gurgaon

Gulshan Yadav, MD
Consultant Pathologist