

Patient Name	Mrs. KALPANA	Client Name	Path Star Diagnostic	Specimen Received	03/03/2019
Age/Sex	48 Years/Female	Client Code	MOLQ1098CM	Specimen Type	Tissue
Patient ID	011903030081			Collection Date	03/03/2019
Specimen ID	MOLQ/B-337/19			Report Date	07/03/2019

SURGICAL PATHOLOGY REPORT

Cervical polyp

DIAGNOSIS

Endocervical Polyp

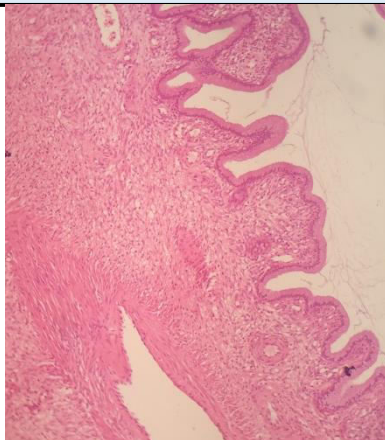

SPECIMEN

Cervical polyp

GROSS

Received autolyzed multiple greyish white tissue piece.

Microscopy

1. Section examined shows endocervical glands having small round nucleus with fibro collagenous tissue.
2. No granuloma and no malignant cells seen.

Note : All biopsy specimen will be stored for 15 (fifteen) days, block and slides for 5 (five) years only from the time of receipt at the laboratory. No request, for any of the above, will be entertained after the due date.

Reference

- i) Rosai and Ackerman's Surgical Pathology.
- ii) Modern Surgical Pathology.

A handwritten signature in black ink, appearing to read 'Gulshan', written over a light blue rectangular background.

**Gulshan Yadav, MD
Consultant Pathologist**