

Patient Name	Mrs. HAJIRA	Client Name	STAR HOSPITAL	Specimen Received	02/03/2019
Age/Sex	60 Years/Female		SANATHNAGER SRINAGER	Specimen Type	Tissue
Patient ID	011903010344			Collection Date	02/03/2019
Specimen ID	MOLQ/B-330/19			Report Date	06/03/2019

SURGICAL PATHOLOGY REPORT

Left Kidney

DIAGNOSIS

Chronic Pyelonephritis.

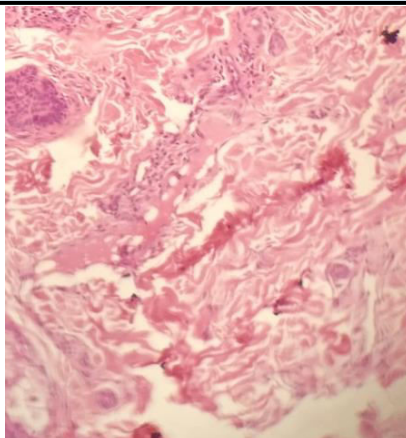

SPECIMEN

Left Kidney

GROSS

Received 11x7cmx4cm long kidney cut section shows dilated calyxeal system with stone in calyxeal system.

Microscopy

1. Upper pole section examined shows glomerulus with ducts and inflammatory cells. No granuloma and no malignant cells seen.
2. Lower pole and mid pole section examined shows glomerulus and duct large number of inflammatory cells between (lymphocyte, polymorphs). No granuloma and no malignant cells seen.
3. Pelvis area section examined shows fibro collagenous tissue, muscles bundles mature adipose cells.

Note : All bi opsys pecimen will be stored for 15 (fifteen)days, block and slides for 5(five) years only from the time of receipt at the laboratory. No request ,for any of the above ,will be entertained a fter the due date.

Reference

- i) Rosai and Ackerman's Surgical Pathology.
- ii) Modern Surgical Pa thology.

Gulshan Yadav, MD
Consultant Pathologist