

Patient Name	Mr. RAVI YADAV	Client Name	Soni Diagnostic,	Specimen Received	01/03/2019
Age/Sex	40 Years/Male		Gurgaon	Specimen Type	Tissue
Patient ID	011903010195	Client Code	MOLQ1082CM	Collection Date	01/03/2019
Specimen ID	MOLQ/B-327/19			Report Date	05/03/2019

SURGICAL PATHOLOGY REPORT

Dermoid cyst

DIAGNOSIS

Keratogenous cyst

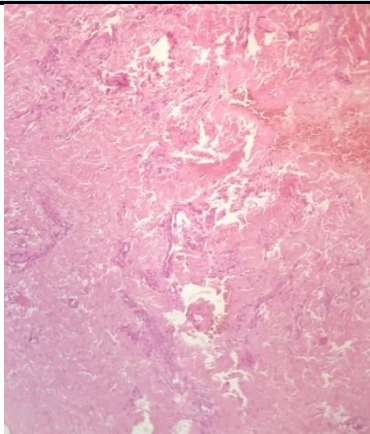

SPECIMEN

Dermoid cyst

GROSS

Received 3x1.5cm long grayish white tissue piece.

Microscopy

- Section examined shows Squamous lining epithelium having round nucleus with hyperkeratosis, parakeratosis.

Note : All biopsy specimen will be stored for 15 (fifteen) days, block and slides for 5 (five) years only from the time of receipt at the laboratory. No request, for any of the above, will be entertained after the due date.

Reference

- Rosai and Ackerman's Surgical Pathology.
- Modern Surgical Pathology.

Gulshan Yadav, MD
Consultant Pathologist