

Patient Name	Mr. LAXMI NARAYN	Client Name	Brijanand Path Lab	Specimen Received	26-Feb-2019
Age/Sex	34/M	Client Code	MOLQ1133CM	Specimen Type	Tissue
Patient ID	011902260079	Ref. Doctor		Collection Date	26-Feb-2019
Specimen ID	MOLQ/B-296-19			Report Date	05-Mar-2019

SURGICAL PATHOLOGY REPORT

Swelling Left Forearm

DIAGNOSIS

PARASITIC INFESTATION WITH MARKED HYPERKERATOSIS AND CALCIFICATIONS

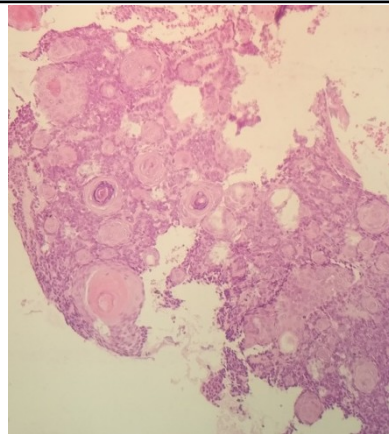

SPECIMEN

Swelling Left Forearm

GROSS

Received 3x2 cm greyish white tissue piece with calcified areas.

Microscopy

- Section examined shows squamous epithelial lining with mild anisonucleosis, hyperkeratosis and parakeratosis with round to oval nucleus. Deeper tissue shows fibrocollagenous tissue along with calcified areas, multinucleated giant cells and mononuclear cell infiltrate.
- No malignant cells and no granuloma seen.

Note : All biopsy specimen will be stored for 15 (fifteen)days, block and slides for 5(five) years only from the time of receipt at the laboratory. No request ,for any of the above ,will be entertained after the due date.

Reference

- Rosai and Ackerman's Surgical Pathology.
- Modern Surgical Pathology.

Gulshan Yadav, MD
Consultant Pathologist