

<b>Patient Name</b>	Mrs. BIMLA DEVI	<b>Client Name</b>	Life Care Path Lab, Tauru	<b>Specimen Received</b>	27/02/2019
<b>Age/Sex</b>	37 Years/Female			<b>Specimen Type</b>	Tissue
<b>Patient ID</b>	011902270187			<b>Collection Date</b>	27/02/2019
<b>Specimen ID</b>	MOLQ/B-307/19			<b>Report Date</b>	04/03/2019

## SURGICAL PATHOLOGY REPORT

### Uterus

#### DIAGNOSIS

**Chronic Cervicitis .**

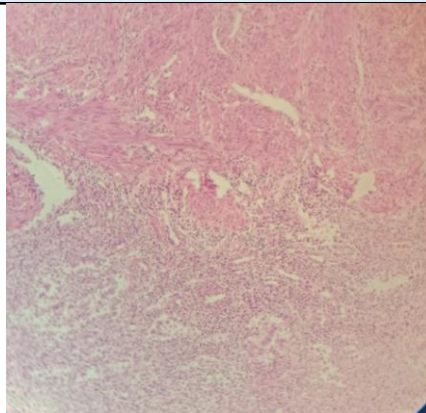

#### SPECIMEN

Uterus

#### GROSS

Received 10.5x4.9cm uterus with cervix.

#### Microscopy

Section examined shows  
 Endometrium with proliferative phase.  
 Myometrium with muscle bundles.  
 Cervix with mononuclear inflammatory cells.

**Note :** All biopsy specimen will be stored for 15 (fifteen)days, block and slides for 5(five) years only from the time of receipt at the laboratory. No request ,for any of the above ,will be entertained after the due date.

#### Reference

- i) Rosai and Ackerman's Surgical Pathology.
- ii) Modern Surgical Pathology.

A handwritten signature in black ink, appearing to read 'Gulshan', written over a light blue rectangular background.

**Gulshan Yadav, MD  
 Consultant Pathologist**