

Patient Name	Mr. Nazir ah	Client Name	Tantray Labs, Jammu & Kashmir	Specimen Received	27/02/2019
Age/Sex	35/M			Specimen Type	Tissue
Patient ID	011902260286			Collection Date	27/02/2019
Specimen ID	MOLQ/B-301/19			Report Date	01/03/2019

SURGICAL PATHOLOGY REPORT

Sigmoid, rectal polyp ?

DIAGNOSIS

Non specific mild inflammation.

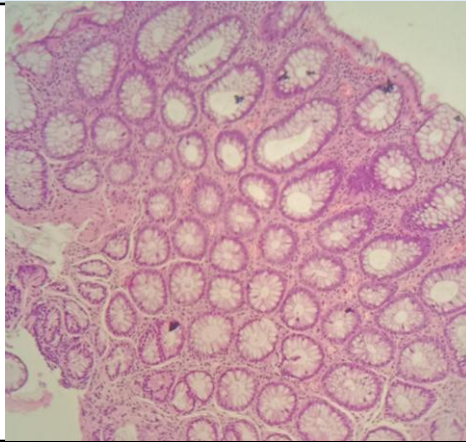

SPECIMEN

Sigmoid, rectal polyp ?

GROSS

Received tiny tissue piece.

Microscopy

1. Section examined shows sub mucosal glands having columnar cells with small round nucleus and mononuclear cells in between blood vessels.

No granuloma and no malignant cells seen.

Note : All biopsy specimen will be stored for 15 (fifteen)days, block and slides for 5(five) years only from the time of receipt at the laboratory. No request ,for any of the above ,will be entertained after the due date.

Reference

- i) Rosai and Ackerman's Surgical Pathology.
- ii) Modern Surgical Pathology.

Gulshan Yadav, MD
Consultant Pathologist