

Patient Name	Mr. BHAGINDER	Client Name	Star Hospital	Specimen Received	26/02/2019
Age/Sex	30/M			Specimen Type	Tissue
Patient ID	011902260205			Collection Date	26/02/2019
Specimen ID	MOLQ/B-300/19			Report Date	01/03/2019

SURGICAL PATHOLOGY REPORT

Lipoma for head

DIAGNOSIS

Fibro Lipoma.

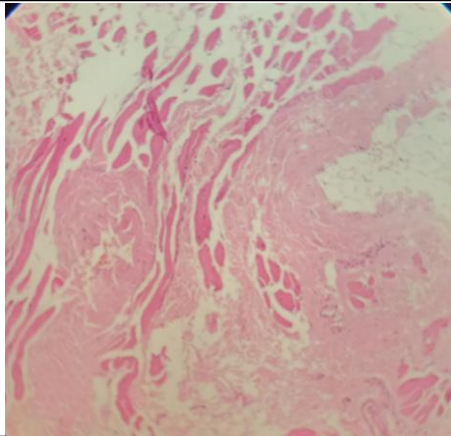

SPECIMEN

Lipoma for head

GROSS

Received multiple greyish white tissue piece.

Microscopy

1. Section examined shows mature adipose cells and fibro collagenous issue, few inflammatory cells. No granuloma and no malignant cells seen.

Note : All biopsy specimen will be stored for 15 (fifteen)days, block and slides for 5(five) years only from the time of receipt at the laboratory. No request ,for any of the above ,will be entertained after the due date.

Reference

- i) Rosai and Ackerman's Surgical Pathology.
- ii) Modern Surgical Pathology.



Gulshan Yadav, MD
Consultant Pathologist