

Patient Name	Mrs. KIRAN	Client Name	Civil Hospital-P	Specimen Received	26/02/2019
Age/Sex	34 Years/Female			Specimen Type	Tissue
Patient ID	011902260196			Collection Date	26/02/2019
Specimen ID	MOLQ/B-299/19			Report Date	01/03/2019

SURGICAL PATHOLOGY REPORT

Lipoma

DIAGNOSIS

Lipoma

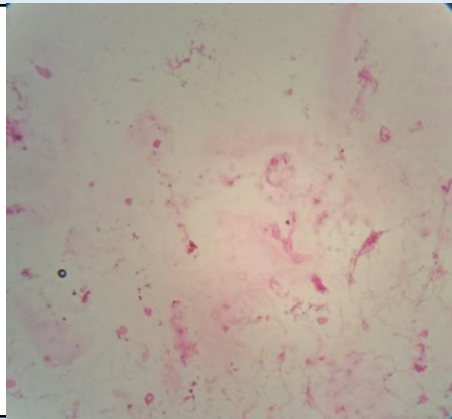

SPECIMEN

Lipoma

GROSS

Received 3x2cm yellowish tissue piece.

Microscopy

Section examined shows mature adipose cells and few inflammatory cells. No granuloma and no malignant cells seen.

Note : All biopsy specimen will be stored for 15 (fifteen)days, block and slides for 5(five) years only from the time of receipt at the laboratory. No request ,for any of the above ,will be entertained after the due date.

Reference

- i) Rosai and Ackerman's Surgical Pathology.
- ii) Modern Surgical Pathology.

Gulshan Yadav, MD
Consultant Pathologist