

Patient Name	Mrs. POONAM	Client Name	Vedic Hospital	Specimen Received	26/02/2019
Age/Sex	22 Years/Female			Specimen Type	Tissue
Patient ID	011902260116			Collection Date	26/02/2019
Specimen ID	MOLQ/B-298/19			Report Date	01/03/2019

SURGICAL PATHOLOGY REPORT

Tubal ligation

DIAGNOSIS

Tube confirmed and unremarkable

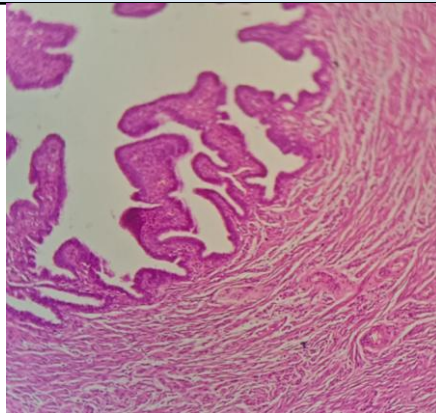

SPECIMEN

Tubal ligation

GROSS

Received 1x0.5cm two tissue piece in single container.

Microscopy

Section examined shows tube confirmed and unremarkable.

Note : All biopsy specimen will be stored for 15 (fifteen)days, block and slides for 5(five) years only from the time of receipt at the laboratory. No request ,for any of the above ,will be entertained after the due date.

Reference

- i) Rosai and Ackerman's Surgical Pathology.
- ii) Modern Surgical Pathology.

**Gulshan Yadav, MD
Consultant Pathologist**