

<b>Patient Name</b>	Mrs. SONIYA	<b>Client Name</b>	Vedic Hospital	<b>Specimen Received</b>	26/02/2019
<b>Age/Sex</b>	27 Years/Female			<b>Specimen Type</b>	Tissue
<b>Patient ID</b>	011902260113			<b>Collection Date</b>	26/02/2019
<b>Specimen ID</b>	MOLQ/B-297/19			<b>Report Date</b>	01/03/2019

## SURGICAL PATHOLOGY REPORT

### Right lumber lump

#### DIAGNOSIS

**Lipoma**

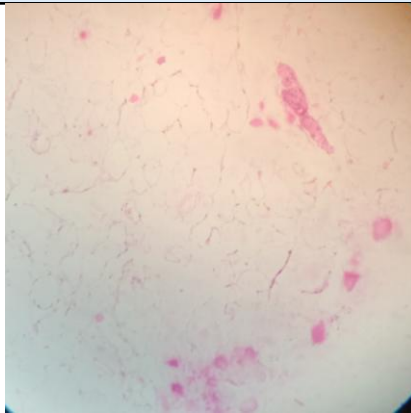

#### SPECIMEN

Right lumber lump

#### GROSS

Received multiple yellowish tissue piece measuring 2x2cm.

#### Microscopy

Section examined shows mature adipose cells and few inflammatory cells. No granuloma and no malignant cells seen.

**Note :** All biopsy specimen will be stored for 15 (fifteen) days, block and slides for 5 (five) years only from the time of receipt at the laboratory. No request ,for any of the above ,will be entertained after the due date.

#### Reference

- i) Rosai and Ackerman's Surgical Pathology.
- ii) Modern Surgical Pathology.

**Gulshan Yadav, MD**  
Consultant Pathologist