

Patient Name	Mr. RAJESH KUMAR	Client Name	Civil Hospital-P	Specimen Received	25/02/2019
Age/Sex	39/M			Specimen Type	Tissue
Patient ID	011902250205			Collection Date	25/02/2019
Specimen ID	MOLQ/B-294/19			Report Date	28/02/2019

SURGICAL PATHOLOGY REPORT

Sebaceous cyst

DIAGNOSIS

Sebaceous cyst

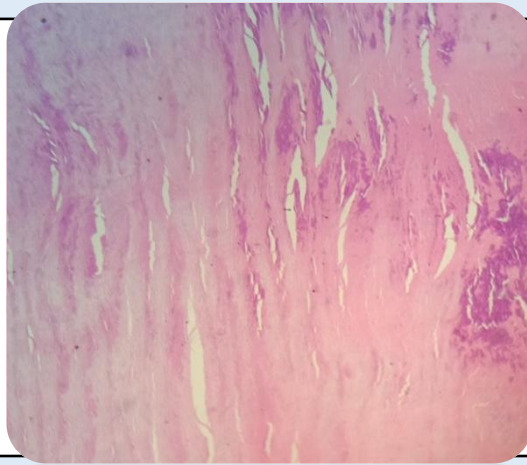

SPECIMEN

Sebaceous cyst

GROSS

Received 8x3cm greyish white tissue piece.

Microscopy

- Section examined shows squamous epithelial lining epithelial with round nucleus and hyperkeratosis and Para keratosis. Deeper tissue shows fibro collagenous tissue and few inflammatory cells. No granuloma and no malignant cells seen.

Note : All biopsy specimen will be stored for 15 (fifteen)days, block and slides for 5(five) years only from the time of receipt at the laboratory. No request ,for any of the above ,will be entertained after the due date.

Reference

- Rosai and Ackerman's Surgical Pathology.
- Modern Surgical Pathology.

Gulshan Yadav, MD
Consultant Pathologist