

Patient Name	Miss. HEMANTI	Client Name	Civil Hospital-P	Specimen Received	23/02/2019
Age/Sex	20Years/Female			Specimen Type	Tissue
Patient ID	011902230206			Collection Date	23/02/2019
Specimen ID	MOLQ/B-286/19			Report Date	28/02/2019

SURGICAL PATHOLOGY REPORT

Ovary

DIAGNOSIS

Cystadenoma

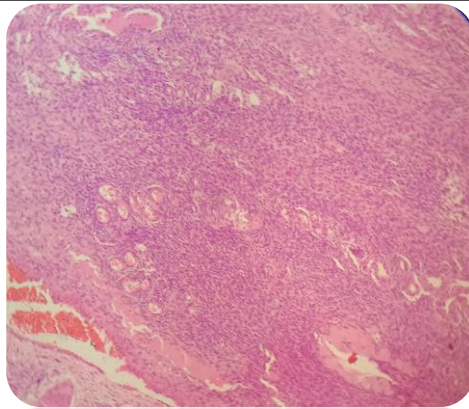

SPECIMEN

Ovary

GROSS

Received 11.5x7cm slip attached ovarian cyst with ovary Para tubal ovarian tube. Cut section shows clear fluid it is bio lobulated

Microscopy

1. Section from the ovary shows luteal cyst.

Section from the cyst shows multi-layered epithelium lining with round to oval nucleus and mild anisonucleosis with stromal cells.

Note : All biopsy specimen will be stored for 15 (fifteen)days, block and slides for 5(five) years only from the time of receipt at the laboratory. No request ,for any of the above ,will be entertained after the due date.

Reference

- i) Rosai and Ackerman's Surgical Pathology.
- ii) Modern Surgical Pathology.

Gulshan Yadav, MD
Consultant Pathologist