

Patient Name	Mrs. ISRAT	Client Name	Civil Hospital-P	Specimen Received	23/02/2019
Age/Sex	26Years/Female			Specimen Type	Tissue
Patient ID	011902230127			Collection Date	23/02/2019
Specimen ID	MOLQ/B-283/19			Report Date	28/02/2019

SURGICAL PATHOLOGY REPORT

Right ruptam ectopic.

DIAGNOSIS

Ectopic pregnancy

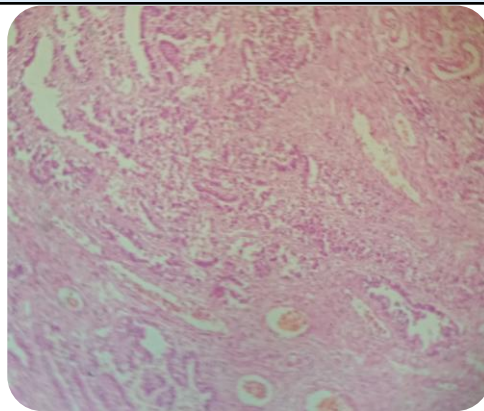

SPECIMEN

Right ruptam ectopic.

GROSS

Received autolyzed tissue piece with blood clot measuring 4x2cm .

Microscopy

1. Section examined tubal lining epithelium with blood clot.
2. No villi and trophoblastic cells seen.

Note : All biopsy specimen will be stored for 15 (fifteen)days, block and slides for 5(five) years only from the time of receipt at the laboratory. No request ,for any of the above ,will be entertained after the due date.

Reference

- i) Rosai and Ackerman's Surgical Pathology.
- ii) Modern Surgical Pathology.

A handwritten signature in black ink, appearing to read 'Gulshan', written over a light blue rectangular background.

Gulshan Yadav, MD
Consultant Pathologist