

Patient Name	Mr. RAJKANT JHA	Client Name	Shri Balaji Multispeciality Hospital-Gurgaon	Specimen Received	22/02/2019
Age/Sex	44/M	Client Code	MolQ1269CM	Specimen Type	Tissue
Patient ID	011902220163	Ref. Doctor		Collection Date	22/02/2019
Specimen ID	MOLQ/B-277/19			Report Date	25/02/2019

SURGICAL PATHOLOGY REPORT
HEMORRHOIDS

DIAGNOSIS

HEMORRHOIDS

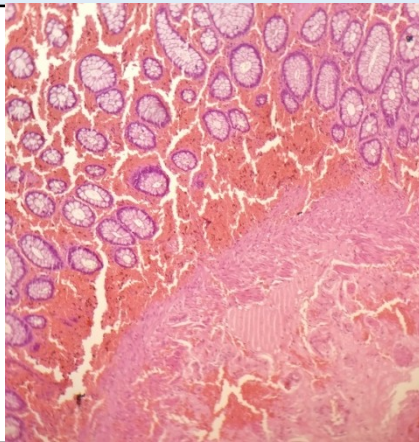

SPECIMEN
Hemorrhoids

GROSS
Received multiple greyish white tissue piece.

Microscopy

1. Section examined shows submucosal glands, fibro collagenous tissue with blood vessels.
2. No granuloma and no malignant cells seen.

Note : All biopsy specimen will be stored for 15 (fifteen)days, block and slides for 5(five) years only from the time of receipt at the laboratory. No request ,for any of the above ,will be entertained after the due date.

Reference

- i) Rosai and Ackerman's Surgical Pathology.
- ii) Modern Surgical Pathology.

Gulshan Yadav, MD
Consultant Pathologist