

<b>Patient Name</b>	<b>Mrs. ZOONA BEGAM W/O AB.HAMID BHAT</b>	<b>Client Name</b>	New Unique Diagnostic Center, Jammu & Kashmir	<b>Specimen Received</b>	19/02/2019
<b>Age/Sex</b>	45Years/Female	<b>Client Code</b>	MolQ1833P	<b>Specimen Type</b>	Tissue
<b>Patient ID</b>	011902190327	<b>Ref. Doctor</b>	BILAS LAB SUMBAL /CHC (SUMBAL HOSPITAL)	<b>Collection Date</b>	19/02/2019
<b>Specimen ID</b>	MOLQ/B-263/19			<b>Report Date</b>	22/02/2019

**SURGICAL PATHOLOGY REPORT**

Omentum

**DIAGNOSIS**

**Kindly co-relate clinically**



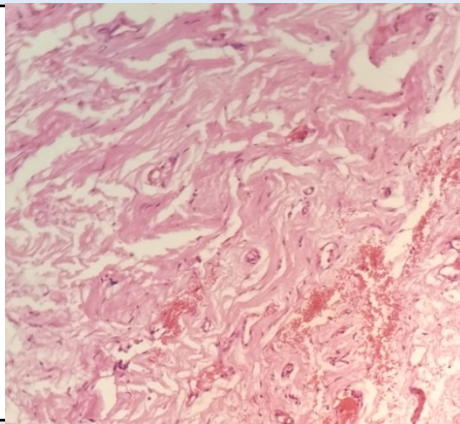

**SPECIMEN**

Omentum

**GROSS**

Received 1x1cm greyish white tissue piece.

**Microscopy**

1. Section examined shows mature adipose cells, blood vessels and fibro collagenous tissue with few inflammatory cells.
2. No granuloma and no malignant cells seen

**Note :** All biopsy specimen will be stored for 15 (fifteen)days, block and slides for 5(five) years only from the time of receipt at the laboratory. No request ,for any of the above ,will be entertained after the due date.

**Reference**

- i) Rosai and Ackerman's Surgical Pathology.
- ii) Modern Surgical Pathology Report generated at MolQ Laboratory, Gurgaon

**Gulshan Yadav, MD  
Consultant Pathologist**