

Patient Name	Mrs. RUBIYA HATIGAM ANG	Client Name	Patients Care Clinical Laboratory, Jammu & Kashmir	Specimen Received	19/02/2019
Age/Sex	32 Years/Female	Client Code	MolQ1839P	Specimen Type	Tissue
Patient ID	011902190276	Ref. Doctor	DR SARA DGO(SZ CLI LAB)	Collection Date	19/02/2019
Specimen ID	MOLQ/B-264/19			Report Date	22/02/2019

SURGICAL PATHOLOGY REPORT

Ectopic Pregnancy?

DIAGNOSIS

Ectopic Pregnancy

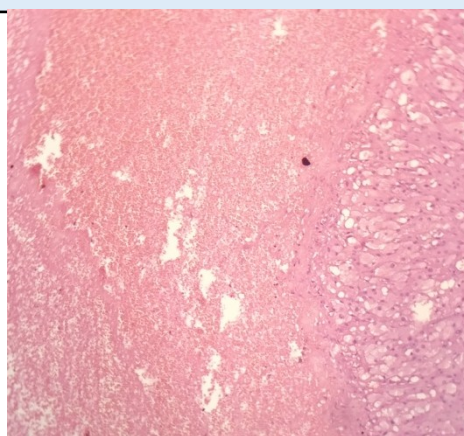

SPECIMEN

Ectopic Pregnancy?

GROSS

Received 5x1.5cm greyish white tissue piece with blood clot.

Microscopy

1. Section examined shows trophoblastic cells and blood clot.
No villi seen.

Note : All biopsy specimen will be stored for 15 (fifteen)days, block and slides for 5(five) years only from the time of receipt at the laboratory. No request ,for any of the above ,will be entertained after the due date.

Reference

- i) Rosai and Ackerman's Surgical Pathology.
- ii) Modern Surgical Pathology Report generated at MolQ Laboratory, Gurgaon

Gulshan Yadav, MD
Consultant Pathologist