

Patient Name	Mrs. ASIFA BASHIR YANGOORA	Client Name	Tantray Labs, Jammu & Kashmir	Specimen Received	19/02/19
Age/Sex	33 Years/Female	Client Code	AUROOOJ LABS	Specimen Type	Tissue
Patient ID	011902190263	Ref. Doctor		Collection Date	19/02/19
Specimen ID	MOLQ/B-266/19			Report Date	22/02/19

SURGICAL PATHOLOGY REPORT

GALL BLADDER.

DIAGNOSIS

CHOLECYSTITIS

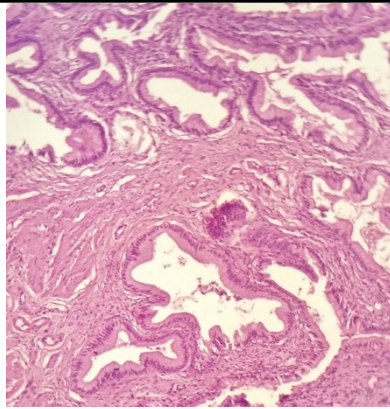

SPECIMEN

Gall Bladder.

GROSS

Received autolyzed 9x3cm long gall bladder already cut open without stones.

Microscopy

- Section examined shows ulcerative mucosa and Rokitansky Aschoff sinus (irregularly shaped tubular structures lined by cuboidal lining epithelium with round to oval nucleus) with fibro collagenous tissue and inflammatory cells (lymphocytes).

Note : All biopsy specimen will be stored for 15 (fifteen)days, block and slides for 5(five) years only from the time of receipt at the laboratory. No request ,for any of the above ,will be entertained after the due date.

Reference

- Rosai and Ackerman's Surgical Pathology.
- Modern Surgical Pathology.

**Gulshan Yadav, MD
Consultant Pathologist**