

Patient Name	Mr. NISAR AH 7636	Client Name	Patients Care Clinical Laboratory,	Specimen Received	19/02/2019
Age/Sex	44 Years/Male		J & K	Specimen Type	Tissue
Patient ID	011902180006	Client Code	MolQ1839P	Collection Date	19/02/2019
Specimen ID	MOLQ/B-262/19	Ref. Doctor	OPD	Report Date	22/02/2019

SURGICAL PATHOLOGY REPORT

Fistula

DIAGNOSIS

Non Specific inflammation.

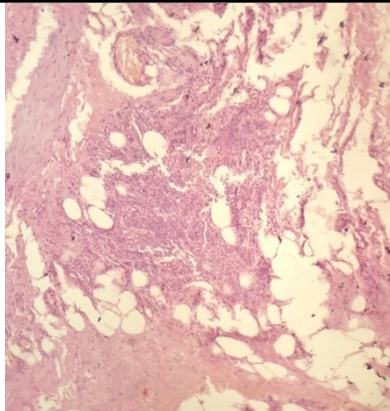

SPECIMEN

Fistula

GROSS

Received 2.5x1.8cm greyish white tissue piece.

Microscopy

1. Section examined shows fibro collagenous tissue, blood vessels and inflammatory cells.

Note : All biopsy specimen will be stored for 15 (fifteen)days, block and slides for 5(five) years only from the time of receipt at the laboratory. No request ,for any of the above ,will be entertained after the due date.

Reference

- i) Rosai and Ackerman's Surgical Pathology.
- ii) Modern Surgical Pathology.

Gulshan Yadav, MD
Consultant Pathologist