

Patient Name	Mr. RAM RUPI	Client Name	Uttam Diagnostics,	Specimen Received	17/02/2019
Age/Sex	45 Years/Female		Agra	Specimen Type	Tissue
Patient ID	011902170020	Client Code	MolQ1359CM	Collection Date	17/02/2019
Specimen ID	MOLQ/B-255/19	Ref. Doctor	DR RADHIKA HOSPITAL	Report Date	20/02/2019

SURGICAL PATHOLOGY REPORT

Uterus

DIAGNOSIS

Chronic Cervicitis.

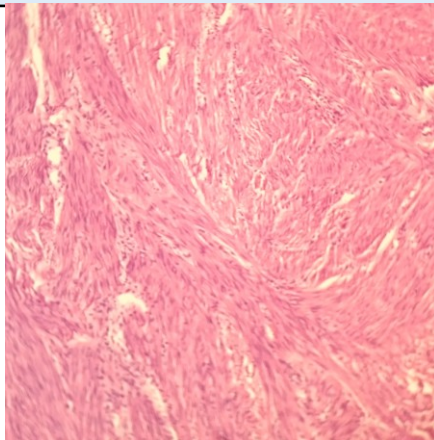

SPECIMEN

Uterus

GROSS

Received 12x5cm uterus with cervix with bilateral adnexa measuring 3x2,2.5x3.0cm .

Microscopy

Section examined shows

1. Endometrium with proliferative phase.
2. Myometrium with adenomyosis.
3. Cervix shows mononuclear inflammatory cells.
4. Ovary with simple cyst and tube unremarkable.
5. Other Ovary with simple cyst and tube unremarkable

Note : All biopsy specimen will be stored for 15 (fifteen)days, block and slides for 5(five) years only from the time of receipt at the laboratory. No request ,for any of the above ,will be entertained after the due date.

Reference

- i) Rosai and Ackerman's Surgical Pathology.
- ii) Modern Surgical Pathology. *Report generated at MolQ Laboratory, Gurgaon*

A handwritten signature in black ink, appearing to read 'Gulshan', written over a light blue rectangular background.

Gulshan Yadav, MD
Consultant Pathologist