

Patient Name	M AKBER DAR	Client Name	Patients Care Clinical	Specimen Received	16/02/2019
Age/Sex	55 YRS/M		Laboratory, Jammu & Kashmir	Specimen Type	Tissue
Patient ID	011902150367	Ref. Doctor	OPD LIFE CARE CLI LAB	Collection Date	16/02/2019
Specimen ID	MOLQ/B-249/19			Report Date	20/02/2019

SURGICAL PATHOLOGY REPORT

LIPOMA

DIAGNOSIS

LIPOMA

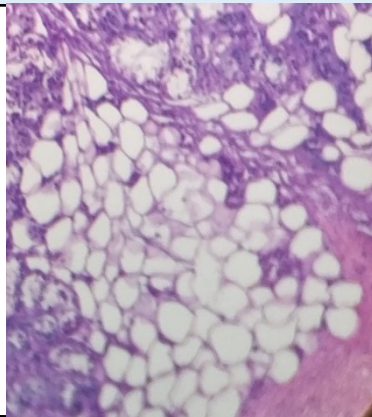

SPECIMEN
LIPOMA

GROSS

Received 6.5x4.1cm yellowish tissue piece

Microscopy

1. Section examined shows mature adipose cells fibro collagenous tissue and few inflammatory cells.
2. No granuloma and no malignant cells seen.

Note : All biopsy specimen will be stored for 15 (fifteen)days, block and slides for 5(five) years only from the time of receipt at the laboratory. No request ,for any of the above ,will be entertained after the due date.

Reference

- i) Rosai and Ackerman's Surgical Pathology.
- ii) Modern Surgical Pathology.

Gulshan Yadav, MD
Consultant Pathologist