

<b>Patient Name</b>	<b>Miss. NAZIYA ( BAGH )</b>	<b>Client Name</b>	New Unique Diagnostic Centre	<b>Specimen Received</b>	16/02/2019
<b>Age/Sex</b>	13 Years/Female		Jammu & Kashmir	<b>Specimen Type</b>	Tissue
<b>Patient ID</b>	011902150364	<b>Client Code</b>	MolQ1833P	<b>Collection Date</b>	16/02/2018
<b>Specimen ID</b>	MOLQ/B-247/19	<b>Ref. Doctor</b>	HEALTH CRESENT	<b>Report Date</b>	20/02/2018

## SURGICAL PATHOLOGY REPORT

### Lipoma

#### DIAGNOSIS

**Fibrolipoma**

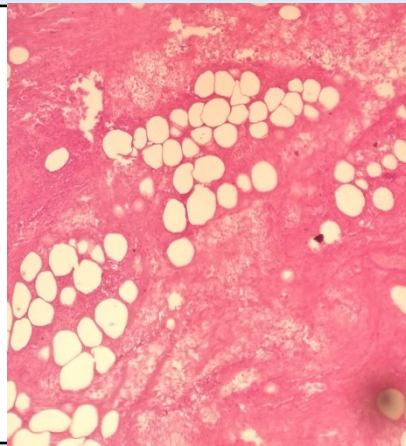

#### SPECIMEN

lipoma

#### GROSS

Received multiple greyish white tissue piece.

#### Microscopy

1. Section examined shows mature adipose cells and fibro collagenous tissue and few inflammatory cells.

No granuloma and no malignant cells seen.

**Note :** All biopsy specimen will be stored for 15 (fifteen) days, block and slides for 5 (five) years only from the time of receipt at the laboratory. No request ,for any of the above ,will be entertained after the due date.

#### Reference

- i) Rosai and Ackerman's Surgical Pathology.
- ii) Modern Surgical Pathology.

**Gulshan Yadav, MD**  
**Consultant Pathologist**