

Patient Name	Mrs. DILSHADA AKHTER MONGHALL	Client Name	Patients Care Clinical Laboratory Jammu & Kashmir	Specimen Received	14/02/2019
Age/Sex	29 Years/Female	Client Code	MolQ1839P	Specimen Type	Tissue
Patient ID	011902130453	Ref. Doc	OPD PATIENTS CARE CLI LAB	Collection Date	14/02/2019
Specimen ID	MOLQ/B-240/19			Report Date	16/02/2019

SURGICAL PATHOLOGY REPORT

GALL BLADDER.

DIAGNOSIS

CHOLECYSTITIS.

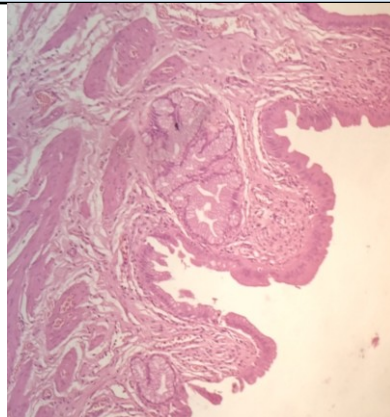

SPECIMEN

Gall Bladder.

GROSS

Received 6.5 x 3.8 cm long gall bladder without stones.

Microscopy

Section examined shows ulcerative mucosa and Rokitansky-Aschoff sinus (irregularly shaped tubular structures lined by cuboidal lining epithelium with round to oval nucleus) with fibro collagenous tissue and inflammatory cells (lymphocytes).

Note : All biopsy specimen will be stored for 15 (fifteen) days, block and slides for 5 (five) years only from the time of receipt at the laboratory. No request ,for any of the above will be entertained after the due date.

Reference

- i) Rosai and Ackerman's Surgical Pathology.
- ii) Modern Surgical Pathology.

**Gulshan Yadav, MD
Consultant Pathologist**