

Patient Name	Mrs. SHANTI DEVI	Client Name	Civil Hospital-P	Specimen Received	13/02/2019
Age/Sex	20 Years/Female		Gurgaon	Specimen Type	Tissue
Patient ID	011902130343	Client Code	MolQ1681P	Collection Date	13/02/2019
Specimen ID	MOLQ/B-236/19			Report Date	16/02/2019

SURGICAL PATHOLOGY REPORT

Ovary and tube

Ectopic pregnancy.

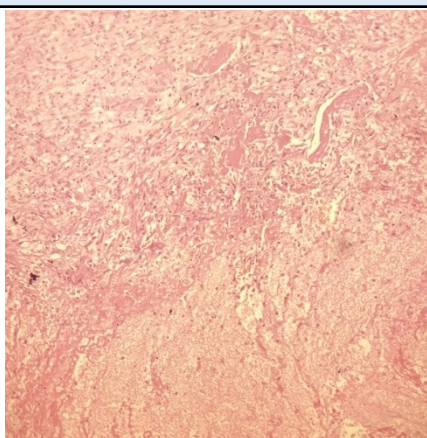

SPECIMEN

Ovary and tube

GROSS

Received 5x3cm ovary with 5x2cm tube with blood clot.

Microscopy

1. Section examined shows tubal lining epithelium with ovarian tissue with blood clot and decidual cells.
2. No trophoblastic cells seen and no villi seen.

Note : All biopsy specimen will be stored for 15 (fifteen) days, block and slides for 5 (five) years only from the time of receipt at the laboratory. No request for any of the above, will be entertained after the due date.

Reference

- i) Rosai and Ackerman's Surgical Pathology.
- ii) Modern Surgical Pathology.

Gulshan Yadav, MD
Consultant Pathologist