

Patient Name	SAMEENA AJAS	Client Name	New Unique Diagnostic Center,	Specimen Received	13/02/2019
Age/Sex	35 YRS/F		Jammu & Kashmir	Specimen Type	Tissue
Patient ID	011902120388	Client Code:	MolQ1833P	Collection Date	13/02/2019
Specimen ID	MOLQ/B-235/19	Ordering Physician	MALLA LAB AJAS	Report Date	16/02/2019

SURGICAL PATHOLOGY REPORT

GALL BLADDER.

DIAGNOSIS

CHRONIC CHOLECYSTITIS.

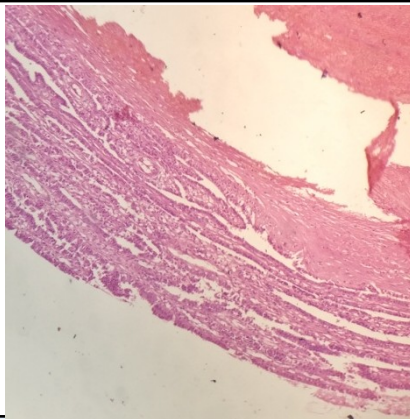

SPECIMEN

Gall Bladder.

GROSS

Received autolyzed 6.9x3.2cm long gall bladder no stone.

Microscopy

1. Section examined shows autolytic changes seen and autolytic ulcerative lining epithelium with inflammatory cells .

Note : All biopsy specimen will be stored for 15 (fifteen) days, block and slides for 5 (five) years only from the time of receipt at the laboratory. No request ,for any of the above will be entertained after the due date.

Reference

- i) Rosai and Ackerman's Surgical Pathology.
- ii) Modern Surgical Pathology.

**Gulshan Yadav, MD
Consultant Pathologist**