

Patient Name	Mrs. RITU	Client Name	Path Star Diagnostic	Specimen Received	12/02/2019
Age/Sex	24 Years/Female	Client Code	MOLQ1098CM	Specimen Type	Tissue
Patient ID	011902120153			Collection Date	12/02/2019
Specimen ID	MOLQ/B-226/19			Report Date	15/02/2019

SURGICAL PATHOLOGY REPORT

Dermoid cyst

Dermoid cyst

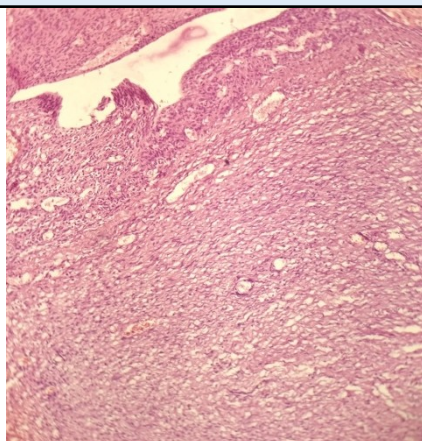

SPECIMEN

Dermoid cyst

GROSS

Received autolyzed 3x3,3.5x2.9cm greyish white tissue piece.

Microscopy

1. Section examined shows Squamous mucosal lining epithelium with round to oval nucleus, stromal cells, blood vessels, fibro collagenous tissue.
2. No granuloma and no malignant cells seen.

Note : All biopsy specimen will be stored for 15 (fifteen) days, block and slides for 5 (five) years only from the time of receipt at the laboratory. No request for any of the above, will be entertained after the due date.

Reference

- i) Rosai and Ackerman's Surgical Pathology.
- ii) Modern Surgical Pathology.

Gulshan Yadav, MD
Consultant Pathologist